A review of magnetic resonance enterography based Crohn's disease activity indices in paediatric patients

Roma B. Herman¹, Paulina Dumnicka², Krzysztof Fyderek¹

¹Department of Paediatrics, Gastroenterology and Nutrition, Jagiellonian University Medical College, University Children's Hospital of Cracow, Krakow, Poland

²Department of Medical Diagnostics, Faculty of Pharmacy, Jagiellonian University Medical College, Krakow, Poland

Gastroenterology Rev 2022; 17 (3): 190–195 DOI: https://doi.org/10.5114/pg.2022.114753

Key words: magnetic resonance imaging, paediatrics, inflammatory bowel diseases, gastrointestinal diseases.

Address for correspondence: Roma B. Herman MD, Department of Paediatrics, Gastroenterology and Nutrition, Jagiellonian University Medical College, University Children's Hospital of Cracow, 265 Wielicka St, 30-663 Krakow, Poland, e-mail: romabeataherman@gmail.com

Abstract

Magnetic resonance enterography (MRE) is a commonly used method for non-invasive diagnosing and following of inflammatory bowel disease (IBD). Numerous reviews that compare and discuss MRE-based Crohn's disease (CD) activity indices for adults have been published; however, no reviews of this kind have been published for children. Following a PubMed database literature search (January 2008 – November 2021), out of 316 research papers, 10 original papers about MRE-CD activity indices were included in the analysis. Four MRE-based scoring systems were discussed: Magnetic Resonance Index of Activity (MARIA), the Crohn's Disease Magnetic Resonance Imaging Index (CDMI), the Magnetic Resonance Enterography Global Score (MEGS) and the Visual Analogue Scale (VAS). This review revealed that in the last 13 years, studies have proven that MRE-based CD activity indices correspond with endoscopic findings and clinical scores of CD activity.

Introduction

Crohn's disease (CD) is a chronic inflammatory bowel disease (IBD) characterized by transmural inflammation. The utility of magnetic resonance enterography (MRE) for active inflammatory disease evaluation in children and adolescents with IBD was demonstrated in a recent meta-analysis [1]. MRE was included as the diagnostic tool for assessment of the small bowel in the Revised Porto Criteria (2014) by the Society for Paediatric Gastroenterology Hepatology and Nutrition (ESPGHAN) [2]. Studies referring to MRE-based indices in adults have been previously reviewed [3]; however, data obtained in the paediatric population have not yet been compiled.

The aim of this paper is to review the developments in MRE-based CD activity indices in paediatric patients and to sum up their diagnostic performance in children.

Methods

A literature search of the PubMed database (January 2008 – November 2021) was performed to review the developments in MRE-based CD activity indices

in paediatric patients (Figure 1). The following MESH terms: (Magnetic Resonance Imaging) AND (Crohn's disease) as well as the following advanced filters: English, Child: birth-18 years, Infant: birth-23 months, Child: 6-12 years, Infant: 1-23 months, Preschool Child: 2-5 years, Adolescent: 13–18 years were applied. In the first phase (searching by title and abstract), case reports, case series, reviews, and guidelines were excluded. In the second phase, full text screening for words such as (index) or (indices), (score), (scale), and (activity) was performed, and papers that did not refer to MR-based CD activity indices were excluded. In the third phase, only indices that were previously evaluated in adults or those that were used more than once in original research papers, but not by the same author, were included in the analysis. Additionally, indices which were dedicated to assessing perianal CD were excluded. The reference list of the articles chosen for inclusion in the analysis was screened to identify other studies for inclusion. The papers finally selected for the analysis were critically evaluated in terms of their diagnostic accuracy and correlation with the following: the Simple Endoscopic Score for Crohn's Disease (SES-CD) [4], the Paediatric Crohn's Disease Activity Index (PCDAI) [5], C-reactive protein (CRP), and faecal calprotectin. Ethical approval and informed consent were not required for this study.

Results

In the first phase, out of 316 studies, 77 papers matched the selection criteria. In the second phase, we found 15 publications that referred to MRE CD activity indices. In the third phase, we excluded the indices that were used only once or those which were not evaluated previously in adults. One score, the Enterography Activity Index (EAI) [6], was excluded because it was used twice by the same author. At the end of the selection process, 10 original research papers were included in the analysis (Figure 1). Four MRE scoring systems were reviewed: the Magnetic Resonance Index of Activity (MARIA), the Crohn's Disease Magnetic Resonance Imaging Index (CDMI), the Magnetic Resonance Enterography Global Score (MEGS), and the Visual Analogue Scale (VAS). The MARIA, MEGS, and VAS were evaluated against the SES-CD (Table I) [7–16].

Magnetic Resonance Index of Activity (MARIA)

The first analysed index, the Magnetic Resonance Index of CD Activity (MARIA), was created in 2009 by Rimola *et al.* for adult patients [17]. As a reference standard, the researchers used ileocolonoscopy assessed by the Crohn's Disease Endoscopic Index of Severity (CDEIS) [18]. Radiological assessment was based on changes in MRE images observed prior to and after intravenous contrast administration. The global and segmental MARIA scores are represented by the following formulas:

- global MARIA = distal ileum MARIA score + ascending colon MARIA score + transverse colon MARIA score + descending colon MARIA score + sigmoid colon MARIA score + rectum MARIA score;
- segmental MARIA = 1.5 × wall thickness (mm) + 0.02
 × relative contrast enhancement (RCE) + 5 × oedema
 + 10 × ulceration.

The global and segmental MARIA score is recommended by the ECCO-ESGAR Guidelines for Diagnostic Assessment in adult IBD [19]. MARIA was also evaluated in the paediatric population. Pomerri *et al.* [8] were the first to assess the accuracy of MARIA and MEGS. As their reference standard, they used PCDAI. They found that global MARIA showed weak-to-moderate correlation with PCDAI. In 21 patients, they assessed the correlation between global MARIA and SES-CD, which was moderate to strong [8]. In the multicentre clinical project (ImageKids) sub-study, moderate correlations were found between ileal MARIA sub-score and SES-CD as well as between global MARIA and SES-CD. The authors concluded that MARIA can be used to impute the ileal simple endoscopic score of CD in paediatric patients in whom ileal intubation was not achieved. They proposed the following regression model: CD ileum = $1.145 + 0.169 \times$ MARIA ileum rounded to the nearest whole number [9].

MARIA was also used to monitor treatment response in children with luminal moderate-to-severe CD. Kang *et al.* showed that after 1 year of treatment with combined immunosuppression (infliximab (IFX) and azathioprine (AZA)), delta MARIA correlates with delta SES-CD (R = 0.817, p < 0.001) [7]. Moreover, delta MARIA correlates with delta CRP, erythrocyte sedimentation rate (ESR), and albumin values [7].

MARIA is the best validated MRE-based CD activity index, but it also has significant limitations in the paediatric population. Firstly, it requires peroral and rectal preparation. In paediatric studies, rectal preparation was not performed, which is understandable because an additional water enema in children can significantly jeopardize the feasibility. However, avoiding rectal enema resulted in low correlation between MARIA and SES-CD in the per segment analysis [8, 9]. Secondly, MARIA requires the use of gadolinium contrast to assess relative contrast enhancement of the intestinal

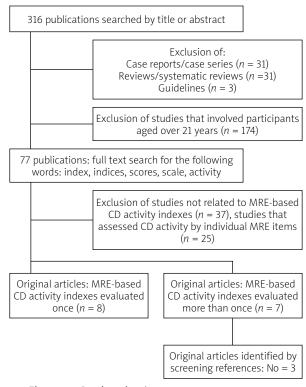

Figure 1. Study selection process

Table I. Summary of main results

Reference	Index	Main results
Kang <i>et al.</i> [7] 2017 No. of patients: 17 Type of article: Prospective	MARIA	 SES-CD and MARIA scores showed correlations on per person (<i>R</i> = 0.699; <i>p</i> < 0.001) and per segment levels (<i>R</i> = 0.596; <i>p</i> < 0.001) Delta SES-CD and MARIA on per person level showed correlation (<i>R</i> = 0.817; <i>p</i> < 0.001) Delta MARIA correlated with delta PCDAI (<i>R</i> = 0.0557; <i>p</i> = 0.02) Delta MARIA correlated with delta CRP (<i>R</i> = 0.671; <i>p</i> = 0.003) The global MARIA cut-off value for predicting mucosal lesions was 46.4 with AUROC 0.88 with sensitivity 0.76 and specificity 0.89
Pomerri <i>et al.</i> [8] 2017 No. of patients: 32 Type of article: Retrospective	MARIA MEGS	1. Global MARIA correlated with SES-CD ($R = 0.70$, $p = 0.001$) 2. Global MARIA correlated with PCDAI ($R = 0.42$, $p = 0.016$) 3. MEGS correlated with PCDAI ($R = 0.46$, $p = 0.007$) 4. MEGS correlated with CRP ($R = 0.35$, $p = 0.046$)
Weiss <i>et al.</i> [9] 2019 No. of patients: 175 Type of article: Prospective	VAS and MARIA	 Total VAS correlated with SES-CD (<i>R</i> = 0.658; <i>p</i> < 0.001) The agreement between SES-CD and VAS for reflecting MH for ileum and colonic segments was (70–85%; all <i>p</i> < 0.001) VAS reflects MH (i.e., SES-CD < 3) with the sensitivity of 92% (95% CI: 0.84–0.96) and specificity of 53% (95% CI: 0.43–0.63) Ileal MARIA correlated with SES-CD (<i>R</i> = 0.418, <i>p</i> < 0.01) MARIA agreement for reflecting MH was 67% (<i>p</i> = 0.006) Ileal MARIA reflects MH with sensitivity 41.4% (95% CI: 0.74–0.91) and specificity 83.5% (95% CI: 0.29–0.55)
Weinstein-Nakar <i>et al.</i> [10] 2018 No. of patients: 151 Type of article: Prospective	VAS and MARIA	1. Calprotectin levels correlated with VAS ($R = 0.47$; $p < 0.001$) 2. ESR correlated with VAS ($R = 0.33$; $p < 0.001$) 3. CRP correlated with VAS ($R = 0.33$; $p < 0.001$) 4. VAS had a cut-off of < 20 mm for remission, which was validated by MARIA
Lee <i>et al.</i> [11] 2020 No. of patients: 30 Type of article: Retrospective	CDMI	 CDMI score in active CD was higher than in inactive CD patients (<i>p</i> = 0.047) CDMI score accuracy for differentiating active and inactive CD AUROC 0.744 with sensitivity 0.50 and specificity 1.0 at cut-off > 9.0 (<i>p</i> = 0.006) CDMI correlated with PCDAI (<i>R</i> = 0.656; <i>p</i> < 0.01) CDMI correlates with CRP (<i>R</i> = 0.459; <i>p</i> < 0.05)
Radhakrishnan <i>et al.</i> [12] 2020 No. of patients: 24 Type of article: Retrospective	CDMI and MEGS	 MEGS correlated with PCDAI (<i>R</i> = 0.724, <i>p</i> < 0.001) CDMI correlated with PCDAI (<i>R</i> = 0.661, <i>p</i> = 0.0004)
Cococcioni <i>et al.</i> [13] 2021 No. of patients: 25 Type of article: Retrospective	CDMI	1. CDMI correlated with T1 motility score ($R = -0.42$; $p = 0.037$)
Zheng <i>et al</i> . [14] 2020 No. of patients: 52 Type of article: Retrospective	MEGS	 MEGS showed strong correlation with SES-CD (<i>R</i> = 0.70, <i>p</i> < 0.001) MEGS had high accuracy for the detection of inflammation in the terminal ileum: AUROC 0.89 with sensitivity 0.95 and specificity 0.82 MEGS had high accuracy for disease activity in the terminal ileum AUROC 0.81 with sensitivity 0.88 and specificity 0.75
Barber <i>et al.</i> [15] 2016 No. of patients: 15 Type of article: Retrospective	MEGS	 Global MEGS was higher in children with biopsy-proven active inflammation than in those without inflammation at biopsy (p = 0.007) ≥ 1 score of global MEGS predicted the presence of active inflammation on biopsy with sensitivity 0.85 (95% CI: 0.42–0.97) and specificity 0.87 (95% CI: 0.47–0.98)
Barber <i>et al.</i> [16] 2018 No. of patients: 20 Type of article: Retrospective	MEGS	 MEGS correlated with clinical consensus scores (<i>R</i> = 0.598, <i>p</i> = 0.0053) The reproducibility of MEGS was on the segment level (Lin coefficient 0.60 (95% CI: 0.54–0.66) and the patient level 0.61 (95% CI: 0.45–0.73))

MARIA – Magnetic Resonance Index of Activity, CDMI – Crohn's Disease Magnetic Resonance Imaging Index, MEGS – Magnetic Resonance Enterography Global Score, VAS – visual analogue scale, PCDAI – Paediatric Crohn's Disease Activity Index, SES-CD – Simple Endoscopic Score for Crohn's Disease, MH – mucosal healing, CRP – C-reactive protein, AUROC – area under receiver operating characteristic curve, CI – confidence interval. wall. Moreover, MARIA does not evaluate the entire small bowel, nor does it take into account extraintestinal complications. In the assessment of the therapeutic response, normal segments contribute to the global MARIA score, while resected segments cause underestimation. Because of these limitations, and with the increasing use of diffusion-weighted imaging (DWI) in radiological evaluation, a modification of MARIA index, called the Simplified Magnetic Resonance Index of Activity (MARIAs) for CD, has recently been developed and validated in adults. This index provides an accurate tool (high correlation between MARIAs and CDEIS: R = 0.83; p < 0.001) for identifying patients' response to therapy, a tool which does not require paramagnetic contrast. However, the validity of the simplified MARIA in children is yet to be established [20].

 $MARIAs = (1 \times thickness > 3 mm) + (1 \times oedema) + (1 \times fat stranding) + (2 \times ulcers).$

Crohn's Disease Magnetic Resonance Imaging Index (CDMI)

In 2012, Steward *et al.* proposed the Crohn's Disease Magnetic Resonance Imaging Index (CDMI). This index was evaluated against pathology, and in adults it showed sensitivity of 81%, specificity of 70%, and AUROC of 0.77 for predicting acute inflammation [21]. CDMI is calculated using the following formula: CDMI = $1.79 + 1.34 \times$ mural thickness + 0.94 × mural T2 score.

In the study of Lee et al., the CDMI score significantly differed between children with active and inactive CD. This study revealed also a weak-to-moderate correlation between endoscopic findings and CDMI (R =0.42; p < 0.05), although the endoscopic findings were evaluated with the help of a scoring system other than SES-CD [11]. The correlation between CDMI and PCDAI was estimated in 2 studies, and their results were similar: (R = 0.661; p = 0.0004) and (R = 0.656; p < 0.01) [11, 12]. Cococcioni et al. showed a negative correlation between terminal ileum motility and CDMI [13]. Despite its simplicity, CDMI requires peroral preparation and contrast administration. The main limitation of CDMI may stem from the fact that it was designed to evaluate active CD changes only in the terminal ileum and not in the entire small bowel. What is more, CDMI does not include extraintestinal manifestations.

Magnetic Resonance Enterography Global Score (MEGS)

The Magnetic Resonance Enterography Global Score (MEGS) is based on the CDMI. It was designed to better evaluate the extent of the disease. Calculating the global MEGS score is far more complicated than CDMI. It requires summing segmental MEGS scores for each of the 9 gastrointestinal segments (jejunum, ileum, terminal ileum, cecum, ascending, transverse, descending, sigmoid, and rectum) [22].

Global MEGS = score per segment × multiplication score per segment + additional score per patient.

Several studies evaluated the associations between MEGS and endoscopy in paediatric patients. Zheng et al. validated MEGS against SES-CD and showed that MEGS has a strong correlation with SES-CD. The diagnostic accuracy of MEGS for identifying inflammation in the terminal ileum with endoscopy as the reference standard was high [14]. The study by Barber et al. [15] proved that the accuracy in determining the presence of active inflammation on biopsy was comparable for segmental MEGS (specificity 90% (95% CI: 79.5–96.2%) and sensitivity 60% (95% CI: 40.6-77.3%)) and for colonoscopy (specificity 85% (95% CI: 73.4-92.9%) and sensitivity 53.3% (95% CI: 34.3-71.6%)). This study reported that increasing bowel distention did not significantly change the accuracy of detecting active inflammation, although, due to a small number of patients involved, there were large confidence intervals [15]. In another study, Barber et al. [16] showed that the reproducibility of MEGS was poor, both at the segment level and the total patient level. The authors also found a significant positive correlation between MRE and the clinical activity consensus score (R = 0.598, p = 0.0053) [16]. MEGS showed a weak-moderate correlation with PCDAI (R = 0.46; p = 0.007) [8]. There are many advantages of MEGS such as the detection of extraintestinal manifestations and a comprehensive evaluation of the entire gastrointestinal tract including the length of segments affected by the disease, which is claimed to be an important indicator of the total burden of the disease [22]. The main disadvantages of the above-mentioned score involve the requirement of contrast administration and the complexity of calculations, which makes the evaluation of MEGS time-consuming.

Visual Analogue Score (VAS)

The Visual Analogue Score (VAS) is a subjective assessment of the global inflammatory activity shown by MRE at the patient level. In a 2014 conference poster, Focht *et al.* proposed implementing VAS as an MR-based diagnostic tool to assess CD activity in paediatric patients. However, their results showed low correlation with SES-CD (R = 0.37; p < 0.003) [23]. In the multicentre ImigeKids sub study, VAS was assessed for each bowel section and globally for the entire bowel. The severity of inflammation was assessed on the basis of bowel wall thickness, T1 enhancement, T2 hyperintensity, diffusion-weighted imaging signal, mucosal signs of ulcerations, and mesenterial signs [9]. Another study, conducted by Inbar Weinstein-Nakar *et al.*, also assessed the degree of MRE inflammation using the VAS score. To define transmural healing by VAS, they used the MARIA score as a reference standard. Eventually, the best cut-off for VAS indicating an inactive disease was < 19.5 mm with AUROC 0.84; 95% CI 0.74– 0.94. Additionally, the interobserver agreement for the per-segment VAS scoring assessment was high: R =0.81 (95% CI: 0.78–0.83; p < 0.0000001), and for the entire bowel global assessment it was R = 0.76 (95% CI: 0.65–0.83; p < 0.0000001) [10]. Further use of VAS in CD paediatric patients is a subject of debate.

Discussion

The main drawback of MRE in assessing CD activity is the subjectivity of evaluation. This review revealed that there are not many original papers using MRE-derived CD activity scores in the paediatric population and even fewer comparing different MRE-based indices. There are more publications that evaluate individual MRE signs to assess CD activity [24] than those which evaluate MREbased scoring systems. MRE-based CD activity scores correlate with endoscopic findings and clinical activity scores. The reviewed indices were designed to be used in adult patients and were not initially dedicated to assessing CD activity in children. The distribution and aetiology of paediatric IBD is different from adult-onset disease, and MRE examination tolerability in children is lower. Moreover, there are reported differences in MRE imaging findings between adult and paediatric populations [25]. At present, there is no preferred paediatric MREbased CD activity index that would be accepted and approved for better monitoring of paediatric patients, or which could predict disease course and help in clinical decision-making. In response to the increasing demand for more comprehensive MRE measurement methods of CD activity and bowel damage, the multicentre prospective ImageKids study was designed. The ImageKids study aims to construct new MRE-based scoring systems dedicated to paediatric patients: the Paediatric Crohn's Disease MRE Index (PICMI), the Paediatric MRE Damage Index in Crohn's Disease (pMEDIC) and the already published Paediatric MRE-based Perianal Crohn's Disease (PEMPAC) Index. The development of PICMI is underway [9]. It might reduce the frequency of enema and gadolinium contrast use. Unlike the ImageKids study, the other reviewed studies were conducted on relatively small numbers of patients. What is more, there is inconsistency when it comes to the methodology used in the analysed papers, which makes evaluating the capacity of the MREbased CD activity indices difficult.

Transmural healing is reported to be associated with better long-term outcomes in small bowel Crohn's

disease than mucosal healing alone. In adult patients, CDMI and MARIA were able to reflect the responsiveness to anti-tumour necrosis factor treatment on transmural inflammation and stenotic lesions [26, 27]. MARIA was found to predict mucosal healing in adult patients with a specificity of 85.3% [28]. It is assumed that MRE may be also useful in identifying relapse in clinically asymptomatic patients and therefore in supporting clinicians in decision-making [29]. The results from studies performed on adult populations seem to indicate that, although ileocolonoscopy with histopathological examination remains the gold standard for the evaluation of mucosal healing, the radiological assessment of transmural involvement should also be an integral part of the examination, especially in asymptomatic Crohn's disease patients on treatment.

Conclusions

The available evidence on MRE-based CD activity indices in children is insufficient, and the small numbers of patients involved in most studies do not allow for definitive conclusions. However, the reviewed results are encouraging. The studies published over the last 13 years showed the advantages of using CD activity indices in children. The reviewed MRE-based indices integrate imaging findings in a systematic and reproducible manner and help to standardize measured outcomes in clinical trials and academic research. They can provide a quantified clinical decision tool for estimating mucosal and transmural healing and therefore be supportive in the decision-making process regarding therapy. There is an urgent need to develop a specific MRE index of activity for the paediatric population.

Conflict of interest

The authors declare no conflict of interest.

References

- 1. Yoon HM, Suh CH, Kim JR, et al. Diagnostic performance of magnetic resonance enterography for detection of active inflammation in children and adolescents with inflammatory bowel disease a systematic review and diagnostic meta-analysis. JAMA Pediatr 2017; 171: 1208-16.
- Levine A, Koletzko S, Turner D, et al. ESPGHAN revised porto criteria for the diagnosis of inflammatory bowel disease in children and adolescents. J Pediatr Gastroenterol Nutr 2014; 58: 795-806.
- Rozendorn N, Amitai MM, Eliakim RA, et al. A review of magnetic resonance enterography-based indices for quantification of Crohn's disease inflammation. Therap Adv Gastroenterol 2018; 11: 1756284818765956.
- 4. Daperno M, D'Haens G, Van Assche G, et al. Development and validation of a new, simplified endoscopic activity score for

Crohn's disease: the SES-CD. Gastrointest Endosc 2004; 60: 505-12.

- Hyams J, Ferry G, Mandel F, et al. Development and validation of a pediatric Crohn's disease activity index. J Pediatr Gastroenterol Nutr 1991; 12: 439-47.
- Krzesiek E, Nienartowicz E, Iwańczak B. Value of magnetic resonance enterography in diagnosis and treatment follow up in Crohn's disease in children. Adv Med Sci 2020; 65: 214-22.
- Kang B, Choi SY, Chi S, et al. Baseline wall thickness is lower in mucosa-healed segments 1 year after infliximab in pediatric Crohn disease patients. J Pediatr Gastroenterol Nutr 2017; 64: 279-85.
- Pomerri F, Al Bunni F, Zuliani M, et al. Assessing pediatric ileocolonic Crohn's disease activity based on global MR enterography scores. Eur Radiol 2017; 27: 1044-51.
- Weiss B, Turner D, Griffiths A, et al. Simple endoscopic score of Crohn disease and magnetic resonance enterography in children: report from ImageKids Study. J Pediatr Gastroenterol Nutr 2019; 69: 461-5.
- Weinstein-Nakar I, Focht G, Church P, et al. Associations among mucosal and transmural healing and fecal level of calprotectin in children with Crohn's disease. Clin Gastroenterol Hepatol 2018; 16: 1089-97.
- Lee S, Choi YH, Cho YJ, et al. Quantitative evaluation of Crohn's disease using dynamic contrast-enhanced MRI in children and young adults. Eur Radiol 2020; 30: 3168-77.
- 12. Radhakrishnan S, Chellathurai A, Sankaranrayanan S, et al. Role of MR enterography in evaluation of disease activity in pediatric Crohn's disease: correlation between MR enterography and Pediatric Crohn's Disease Activity Index Scores. J Gastrointest Abdom Radiol 2020; 3: 118-25.
- Cococcioni L, Fitzke H, Menys A, et al. Quantitative assessment of terminal ileum motility on MR enterography in Crohn disease: a feasibility study in children. Eur Radiol 2021; 31: 775-84.
- 14. Zheng X, Li M, Wu Y, et al. Assessment of pediatric Crohn's disease activity: validation of the magnetic resonance enterography global score (MEGS) against endoscopic activity score (SES-CD). Abdom Radiol 2020; 45: 3653-61.
- Barber JL, Lozinsky AC, Kiparissi F, et al. Detecting inflammation in the unprepared pediatric colon – how reliable is magnetic resonance enterography? Pediatr Radiol 2016; 46: 646-52.
- Barber JL, Zambrano-Perez A, Olsen ØE, et al. Detecting inflammation in inflammatory bowel disease – how does ultrasound compare to magnetic resonance enterography using standardised scoring systems? Pediatr Radiol 2018; 48: 843-51.
- 17. Rimola J, Rodriguez S, García-Bosch O, et al. Magnetic resonance for assessment of disease activity and severity in ileocolonic Crohn's disease. Gut 2009; 58: 1113-20.
- Bitoun A, Blanchi A, Contou JF, et al. Development and validation of an endoscopic index of the severity for Crohn's disease: a prospective multicentre study. Gut 1989; 30: 983-9.
- Sturm A, Maaser C, Calabrese E, et al. Ecco-esgar guideline for diagnostic assessment in ibd part 2: lbd scores and general principles and technical aspects. J Crohn's Colitis 2019; 13: 273-84E.

- 20. Ordás I, Rimola J, Alfaro I, et al. Development and validation of a simplified magnetic resonance index of activity for Crohn's disease. Gastroenterology 2019; 157: 432-9.
- 21. Steward MJ, Punwani S, Proctor I, et al. Non-perforating small bowel Crohn's disease assessed by MRI enterography: derivation and histopathological validation of an MR-based activity index. Eur J Radiol 2012; 81: 2080-8.
- 22. Makanyanga JC, Pendsé D, Dikaios N, et al. Evaluation of Crohn's disease activity: Initial validation of a magnetic resonance enterography global score (MEGS) against faecal calprotectin. Eur Radiol 2014; 24: 277-87.
- Focht G, Traub T, Church P, et al. P-046: Damage and inflammatory activity in pediatric Crohn's disease (CD) based on radiologist and gastroenterologist physician global assessment. J Crohn's Colitis 2014; 8: S410.
- 24. Church PC, Turner D, Feldman BM, et al. Systematic review with meta-analysis: magnetic resonance enterography signs for the detection of inflammation and intestinal damage in Crohn's disease. Aliment Pharmacol Ther 2015; 41: 153-66.
- 25. MacCioni F, Viola F, Carrozzo F, et al. Differences in the location and activity of intestinal Crohn's disease lesions between adult and paediatric patients detected with MRI. Eur Radiol 2012; 22: 2465-77.
- 26. Tielbeek JAW, Löwenberg M, Bipat S, et al. Serial magnetic resonance imaging for monitoring medical therapy effects in Crohn's disease. Inflamm Bowel Dis 2013; 19: 1943-50.
- 27. Ordás I, Rimola J, Rodríguez S, et al. Accuracy of magnetic resonance enterography in assessing response to therapy and mucosal healing in patients with Crohn's disease. Gastroenterology 2014; 146: 374-82.
- 28. Sakuraba H, Ishiguro Y, Hasui K, et al. Prediction of maintained mucosal healing in patients with crohn's disease under treatment with infliximab using diffusion-weighted magnetic resonance imaging. Digestion 2014; 89: 49-54.
- 29. Morani AC, Smith EA, Ganeshan D, et al. Diffusion-weighted MRI in pediatric inflammatory bowel disease. Am J Roentgenol 2015; 204: 1269-77.

Received: 27.01.2022 Accepted: 26.02.2022